University of Illinois
Veterinary Teaching Hospital
1108 West Hazelwood Drive
Urbana, IL 61802
(217) 333-5300

Test Date: 11/13/2017

Patient:	DN5123301 Branson	**DOB:**	9/28/2017	**Veterinarian:**	Racel Lampe, BVetMed and Kari Foss, DVM, MS, DACVIM (Neurology)
Sex:	Male	**Species:**		**Ref Vet:**	
ID#:		**Weight:**	1.41 kg	**Technician:**	

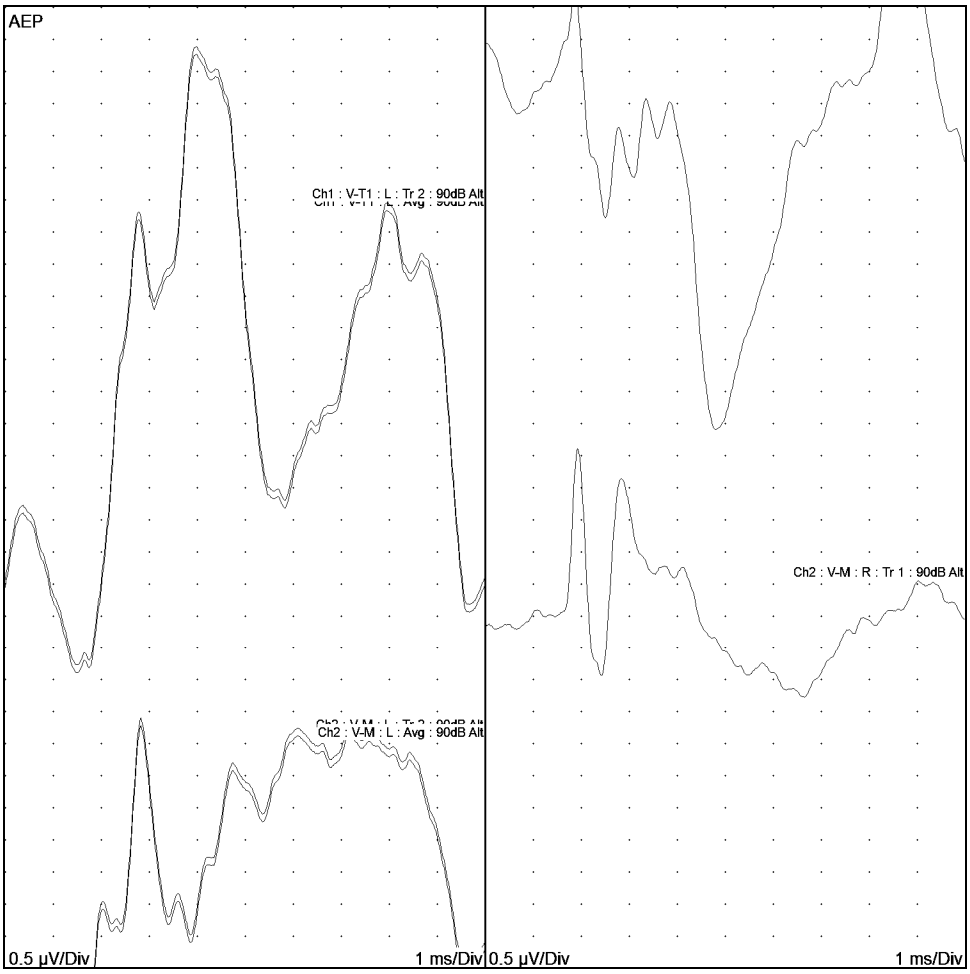

AEP Stim History

Trace Name	Side	Stim Type	Stim Dev.	R/P/F	Envelope	Int. L/R (dB)	Thresh. L/R (dB)	Mask (dB)	Pol.	Avg Cnt	Rej. %	Rep Rate
Ch1 : V-T1 : R : Tr 1 : 90dB Alt	R	Click	Inserts	-	None	Off/90	0/0	Diff 30	Alt	200	0	11.10
Ch2 : V-M : R : Tr 1 : 90dB Alt	R	Click	Inserts	-	None	Off/90	0/0	Diff 30	Alt	200	0	11.10
Ch1 : V-T1 : L : Tr 2 : 90dB Alt	L	Click	Inserts	-	None	90/Off	0/0	Diff 30	Alt	200	0	11.10
Ch2 : V-M : L : Tr 2 : 90dB Alt	L	Click	Inserts	-	None	90/Off	0/0	Diff 30	Alt	200	0	11.10
Ch1 : V-T1 : L : Avg : 90dB Alt	L	Click	Inserts	-	None	90/Off	0/0	Diff 30	Alt	200	0	11.10
Ch2 : V-M : L : Avg : 90dB Alt	L	Click	Inserts	-	None	90/Off	0/0	Diff 30	Alt	200	0	11.10

Patient Complaints:
Examination for congenital deafness

Medications None

Impression: Normal hearing