

University of Illinois
Veterinary Teaching Hospital
1108 West Hazelwood Drive
Urbana, IL 61802
(217) 333-5300

Test Date: 6/22/2015

Patient: ND42804603 (Black) Bransen	DOB: 5/4/2015	Veterinarian: Devon Wallis Hague, DVM, DACVIM (Neurology)
Sex: Male	Species: Canine	
ID#: 100011	Weight: 2.18 kg	

Patient Complaints: OFA BAER

Waveforms:



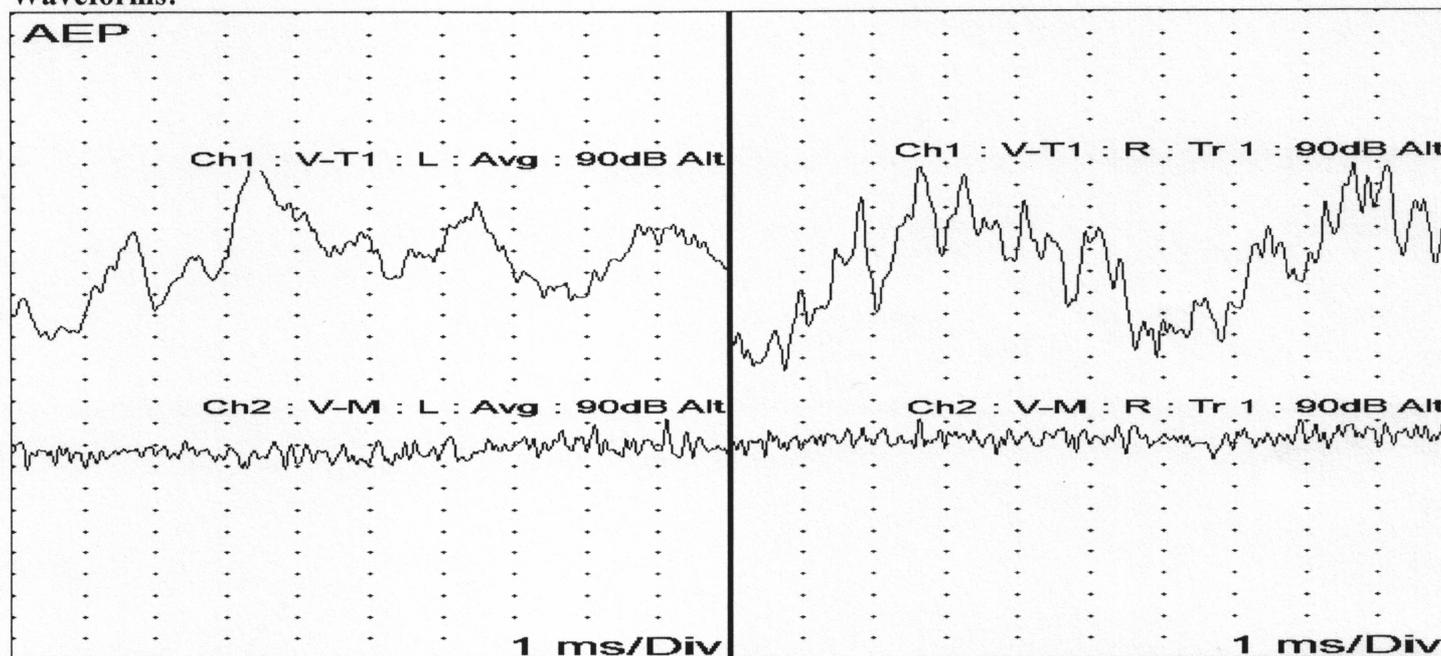

Impression: Normal BAER. Waveforms II and V present bilaterally (artifact present on the right).