

University of Illinois
Veterinary Teaching Hospital
1108 West Hazelwood Drive
Urbana, IL 61802
(217) 333-5300

Test Date: 12/4/2015

Patient:	Katwala's DN442993/02 Branson	DOB:	10/16/2015	Veterinarian:	Devon Wallis Hague, DVM, DACVIM (Neurology)
Sex:	Male	Species:		Ref Vet:	
ID#:	00102960	Weight:	4.46 kg	Technician:	

Patient Complaints:
OFA BAER

Waveforms:



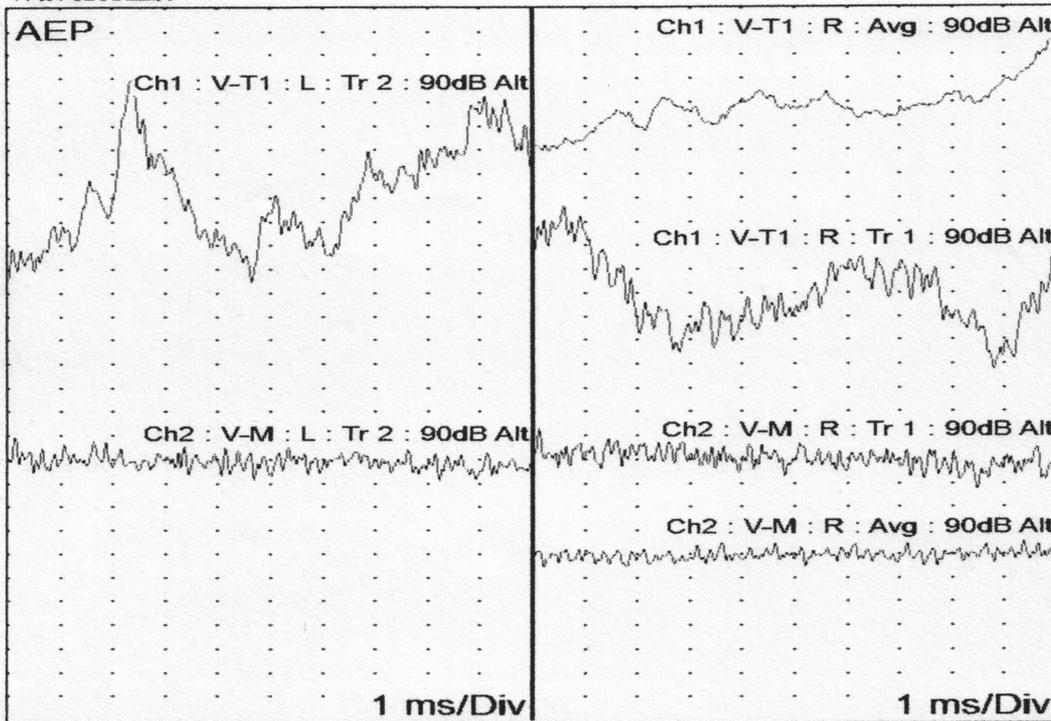

Impression: Normal OFA BAER screening in the left ear. No evidence of normal waveform in the right ear.